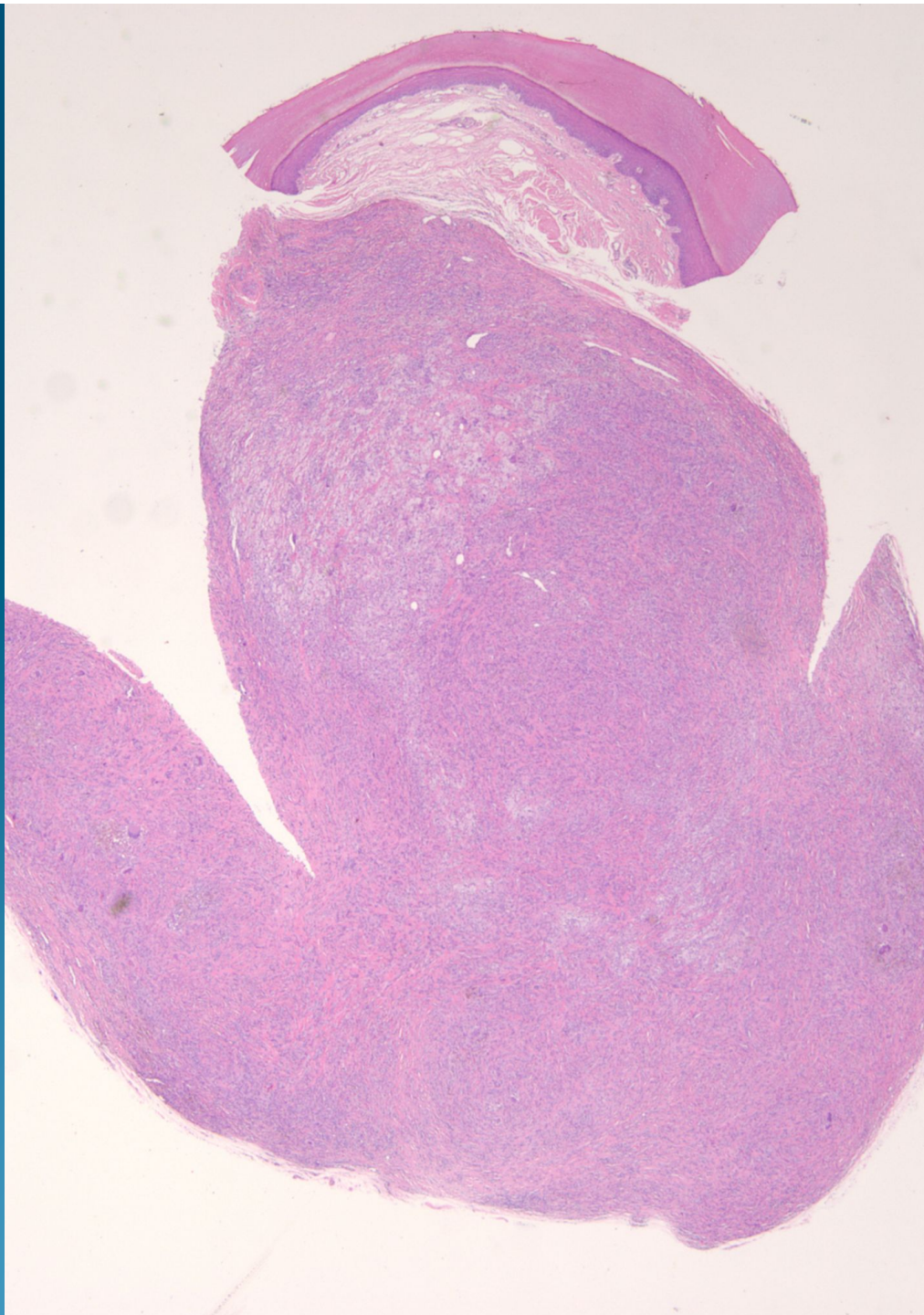
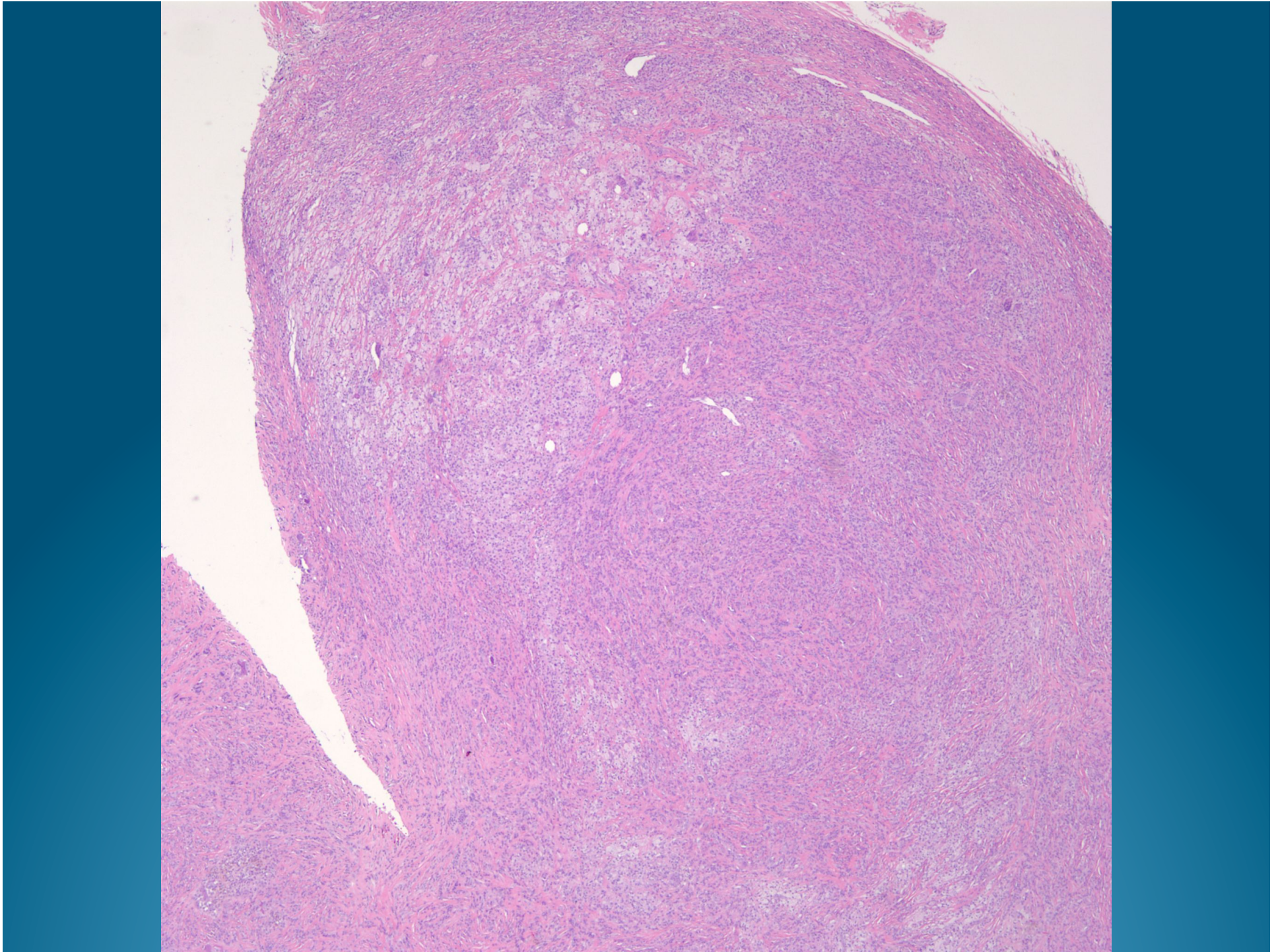
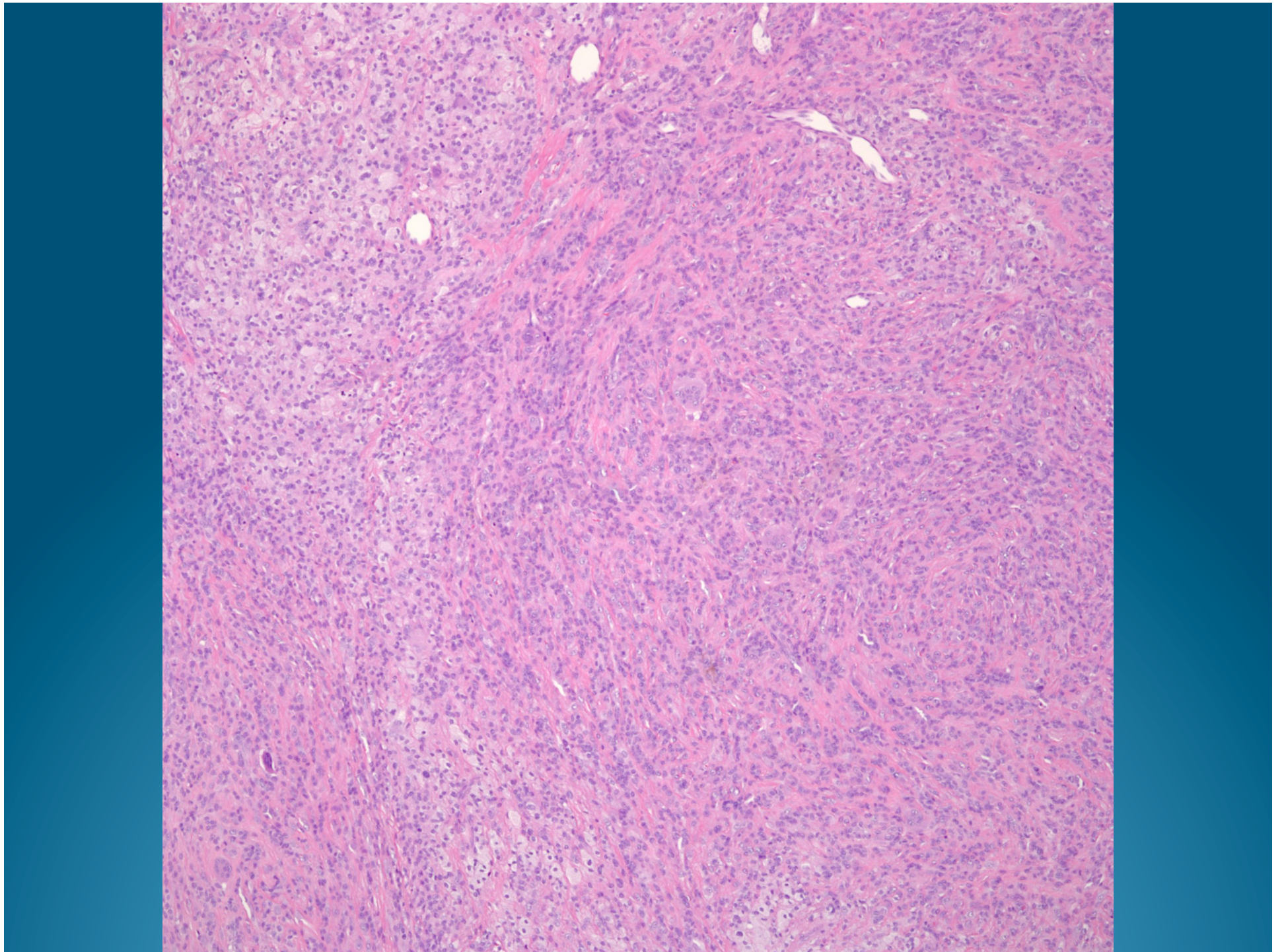
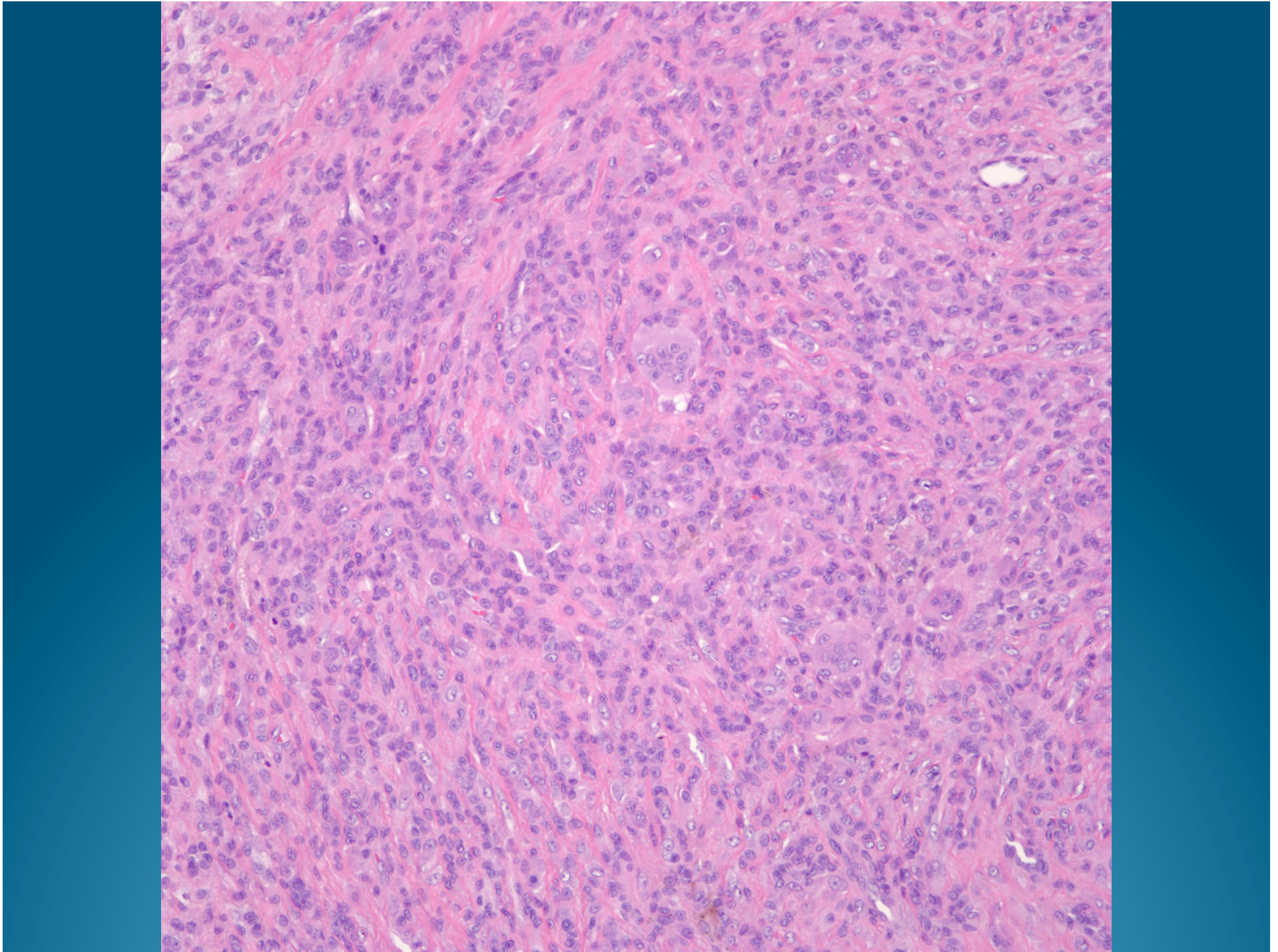
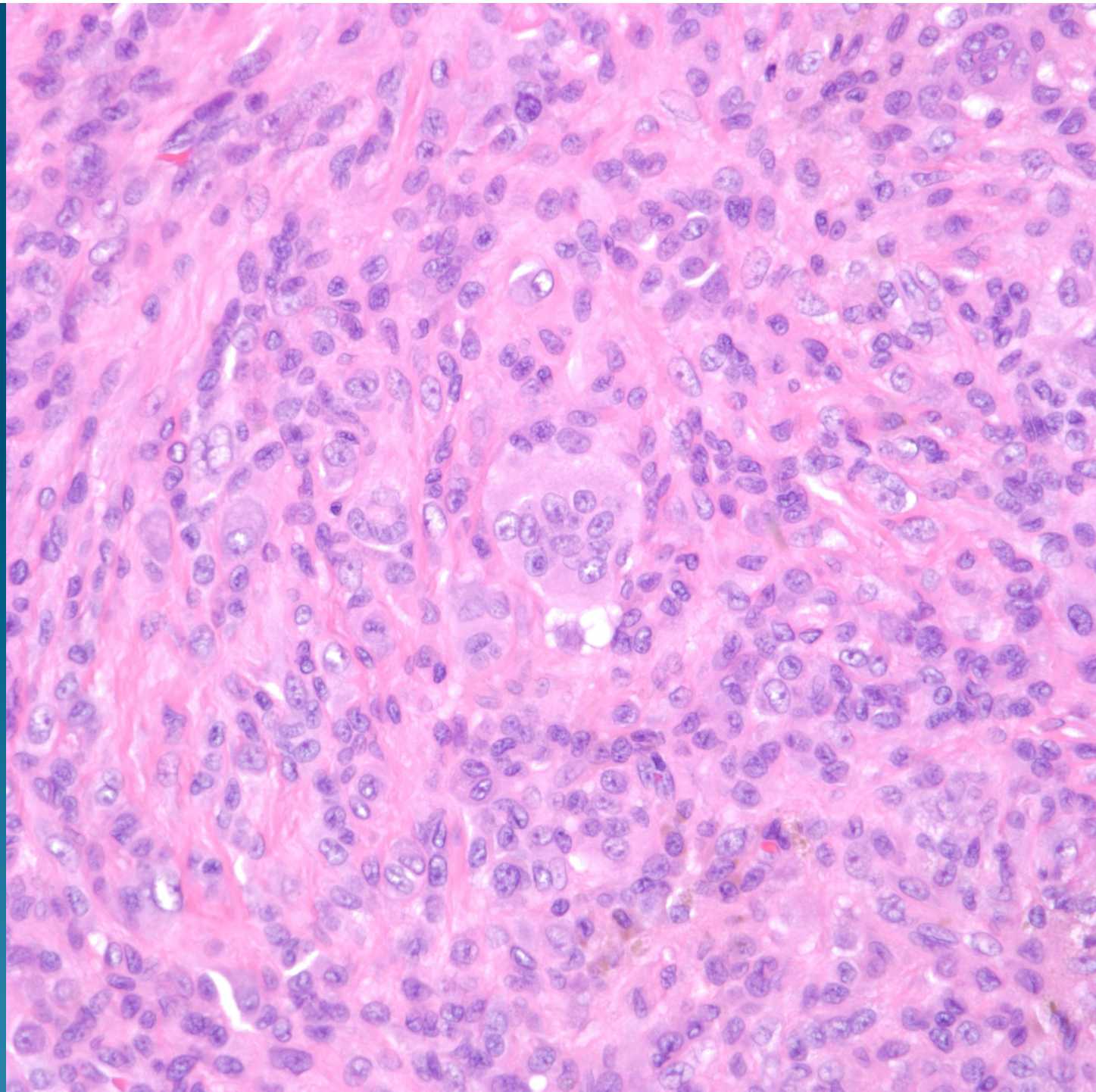










What is the best diagnosis?

- A. Tuberous xanthoma
- B. Atypical fibroxanthoma
- C. Dermatofibroma
- D. Dermatofibrosarcoma protuberans
- E. Giant cell tumor of tendon sheath

Giant cell tumor of tendon sheath

Pearls



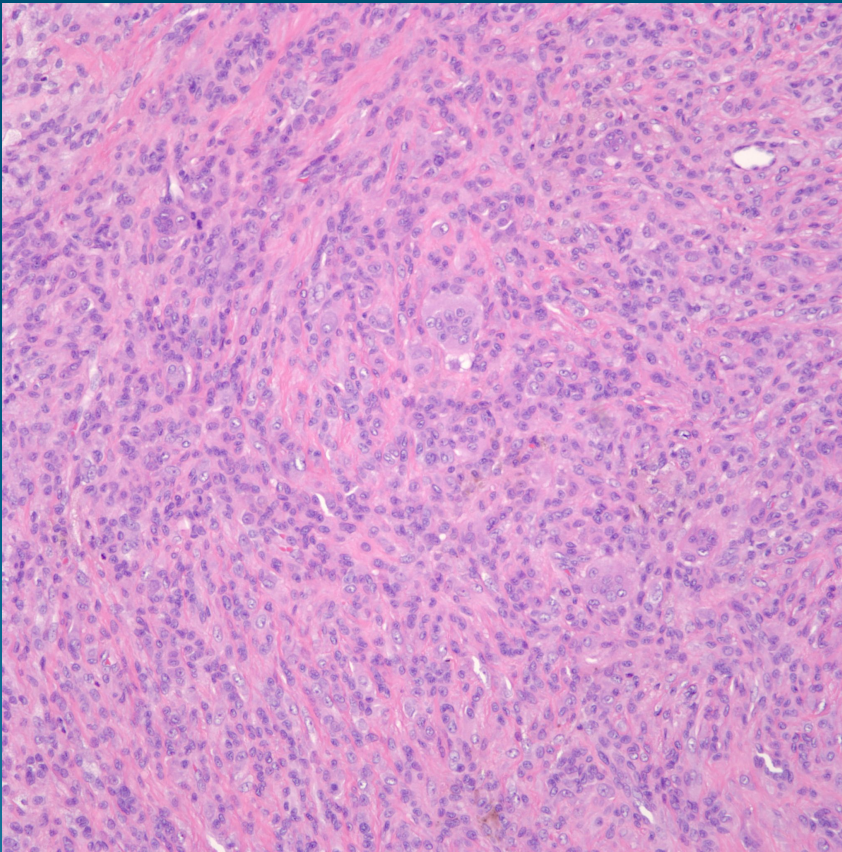

- Circumscribed nodule connected to tendon
- Mixture of spindled and epithelioid cells with scattered multinucleated giant cells
- Variable xanthomatous changes and hemosiderin laden macrophages